ANTERIOR VIEW OF SKULL TO SHOW BONES & OTHER FEATURES

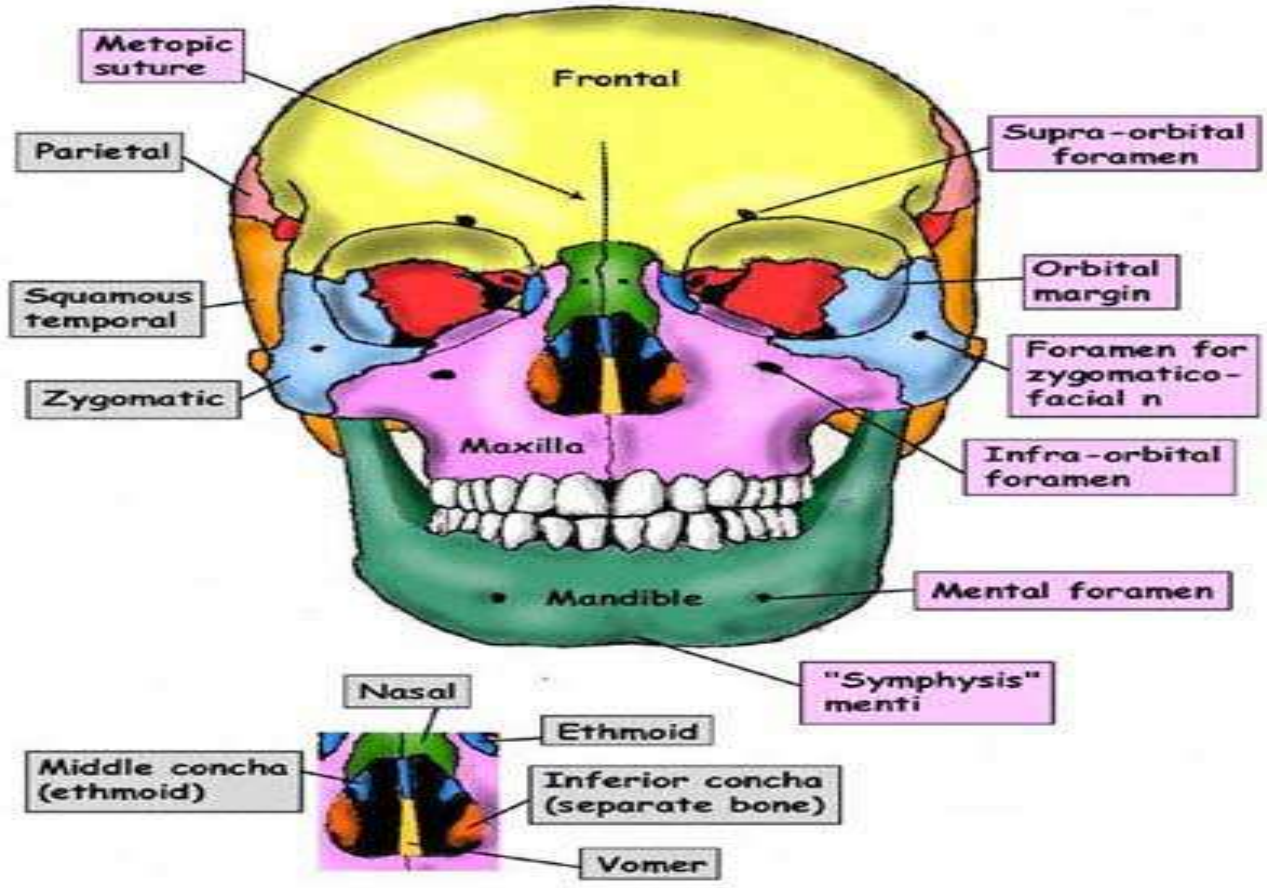

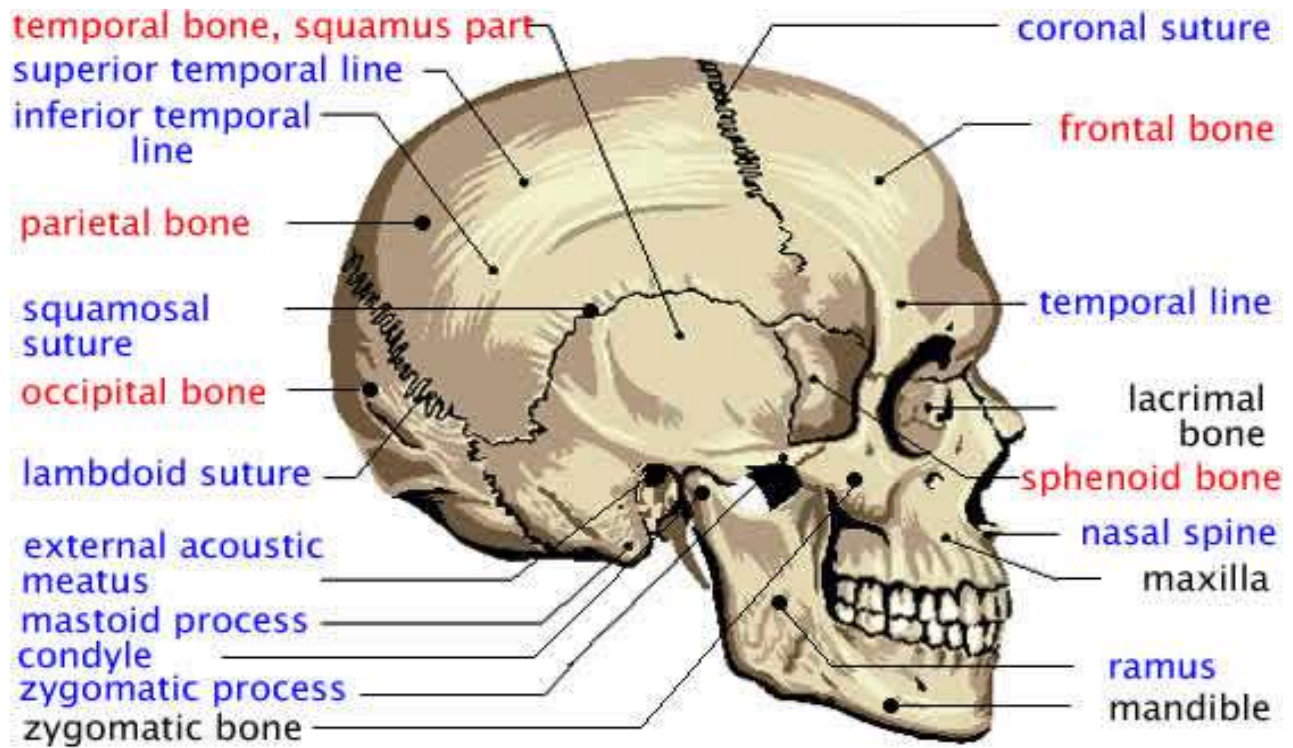

LATERAL VIEW OF SKULL TO SHOW BONES & OTHER FEATURES



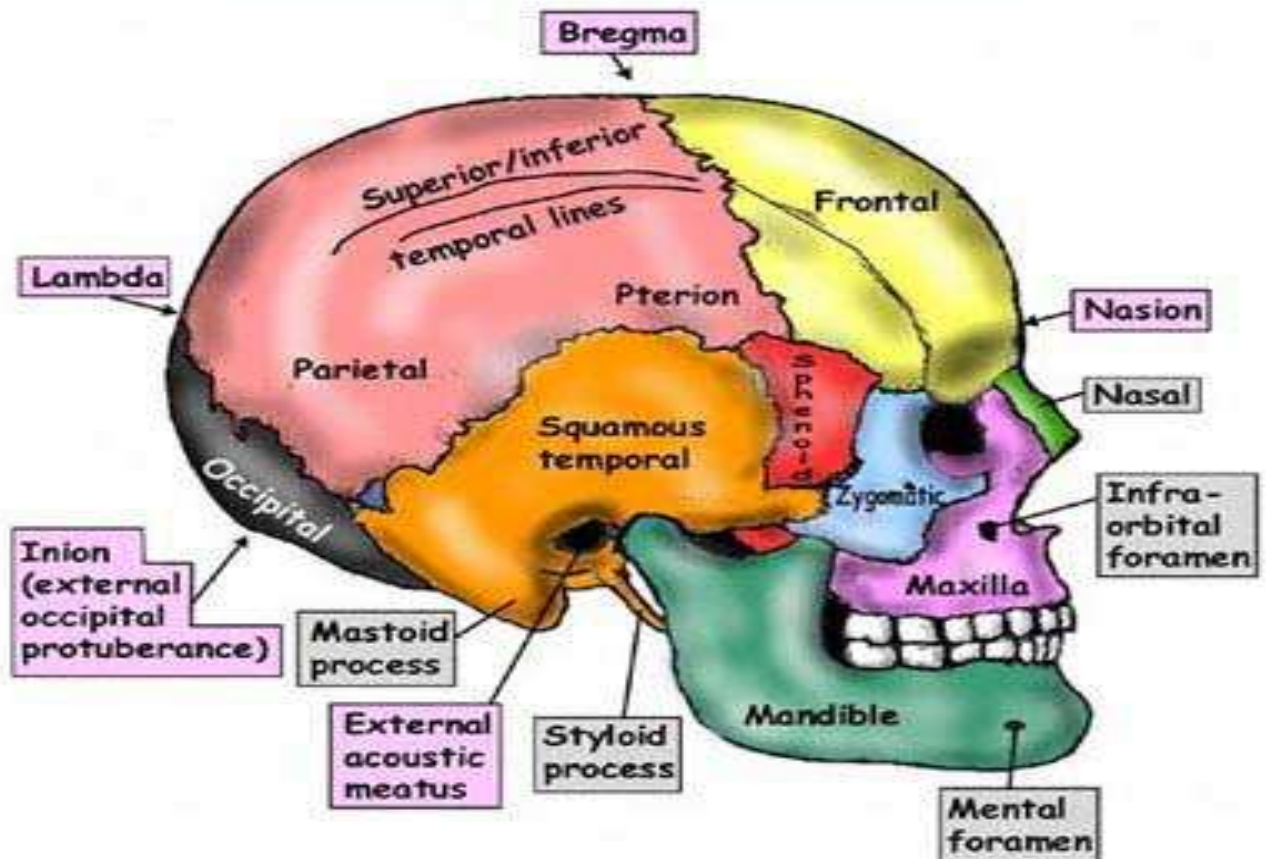

POSTERIOR VIEW OF SKULL TO SHOW BONES & OTHER FEATURES





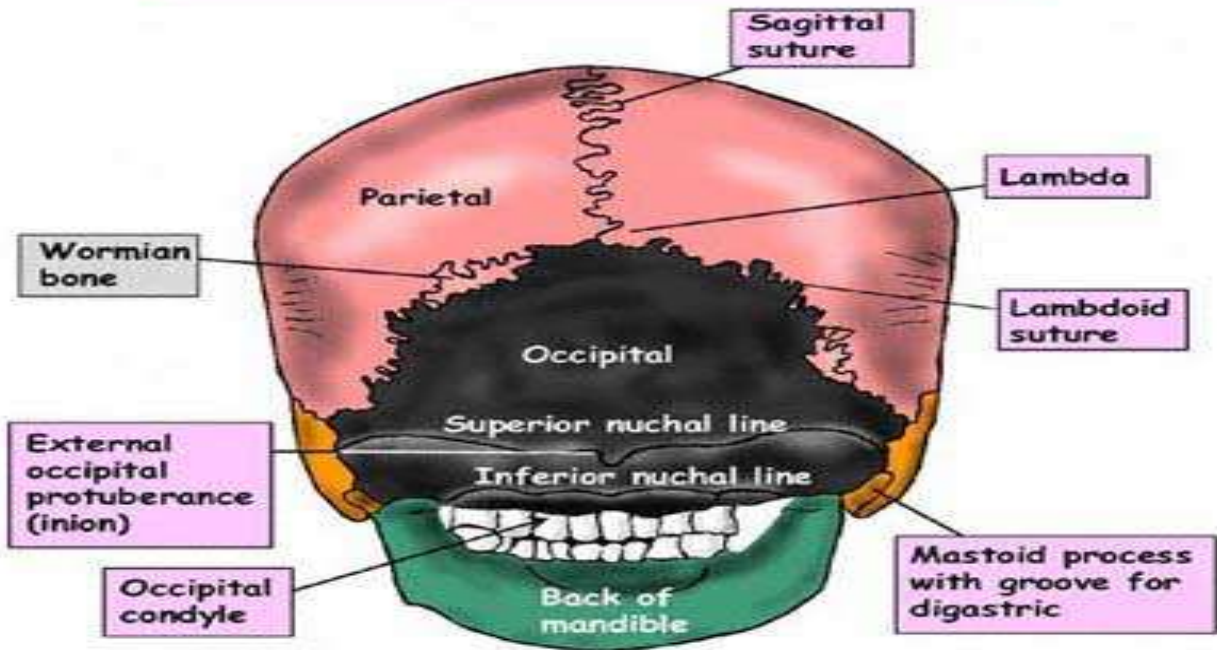

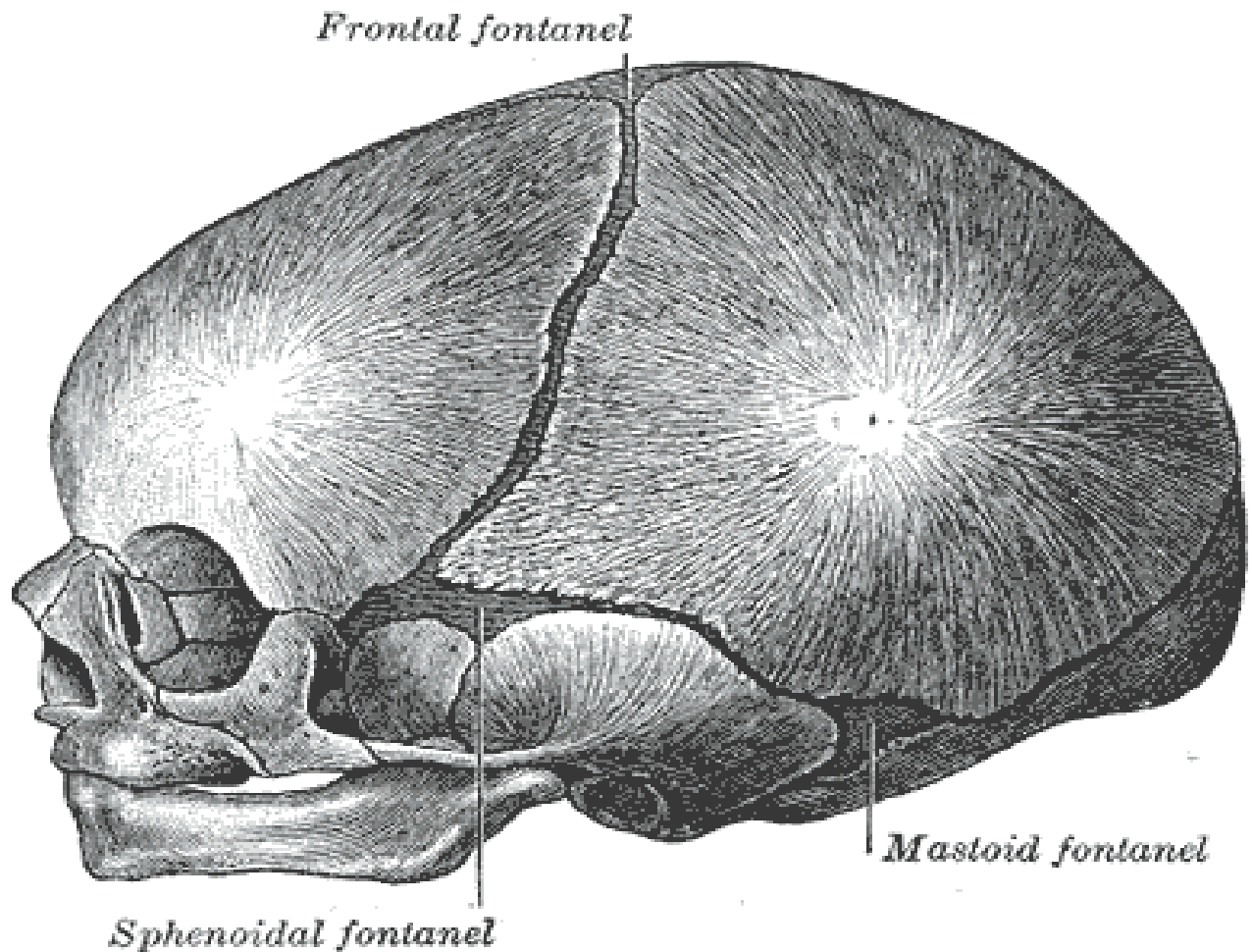

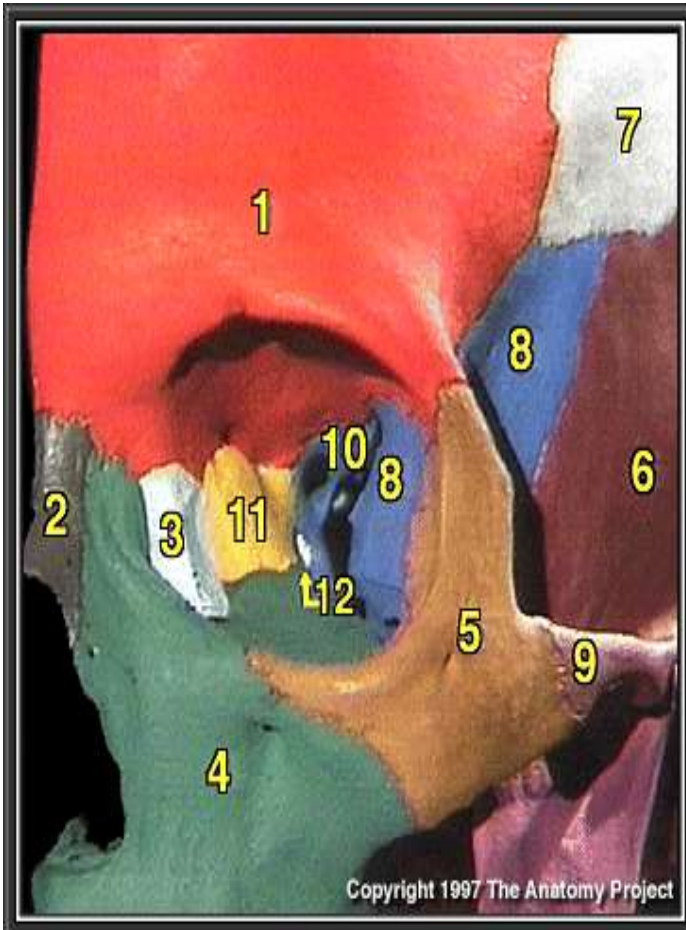

- 1. Frontal bone
- 2. Nasal bone
- 3. Lacrimal bone
- 4. Maxillary bone
- 5. Zygomatic bone
- 6. Temporal bone
- 7. Parietal bone
- 8. Greater wing of sphenoid bone
- 9. Zygomatic process of temporal bone
- 10. Lesser wing of sphenoid bone
- 11. Ethmoid bone
- 12. Palatine bone

Middle Ear
 Ossicles
 (Malleus, Incus, Stapes)

