Fever & skin rash

Dr. Jawad

2021-2022

Objectives:

You need to have an idea about:-

- Definition of fever
- Types of skin rash
- Characteristic features of the rash and significance to determined the etiology.
- Provide a basic overview of the approach to fever and rash

Then we will highlight several fever and rash cases (infectious and non infectious causes) in a case-based format.



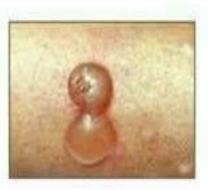

Bulla Circumscribed collection of free fluid > 1 cm

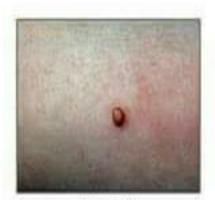

Papule Superficial solid elevated, ≤ 0.5 cm, color varies

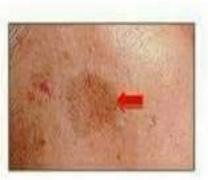

Macule Circularflat discoloration <1cm brown, blue, red or hypopigmented

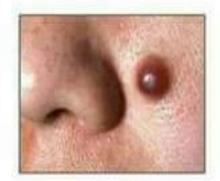

Nodule Circular, Elevated, Solid Lesion >1 cm



Patch Circumscribed Flat Discoloration > 1cm



Plaque Superficial elevated solid flat topped lesion >1 cm

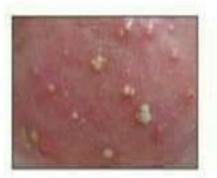

Pustule Vesicle containing puss (inflammatory cells)

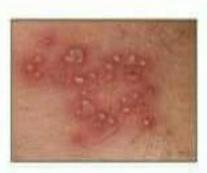

Vesicle Circular collection of free fluid ≤ 1 cm

Case1

• A 1 year old girl is seen for several days history of fever and refusal to eat. Physical examination reveals a slightly dehydrated child with punched out, painful oral ulcers with associated small red macules on the face, palms and soles with some itchy red papules and vesicle over the chest and abdomen.

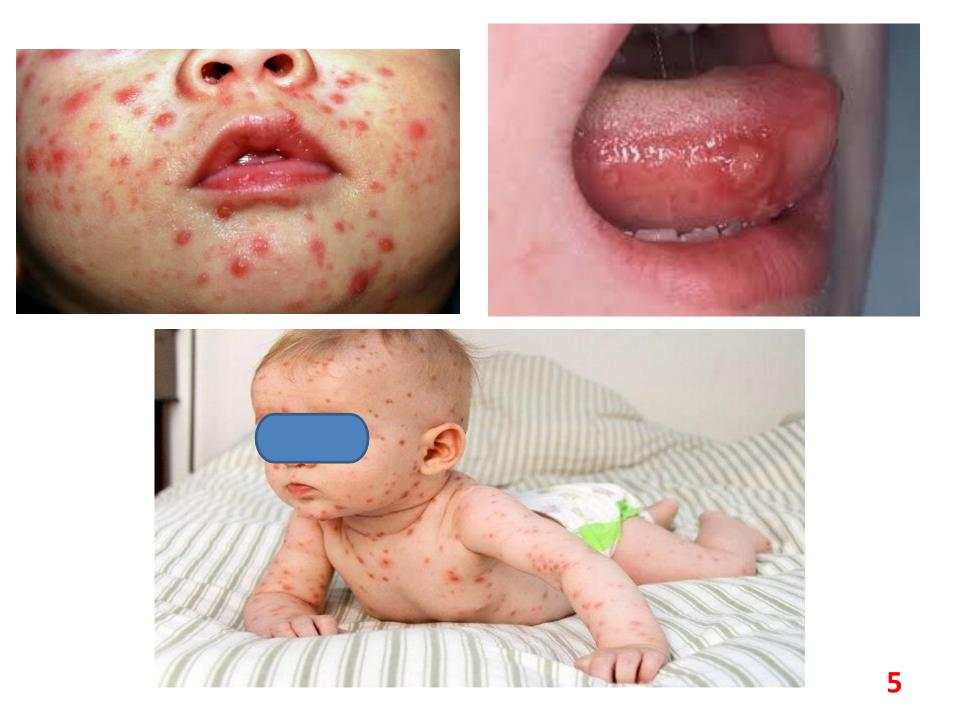

• What other point in the history u want to know?

- What other point in the history u want to know?
- What important signs u want to examine?

- What other point in the history u want to know?
- What important signs u want to examine?
- What is most likely underlying diagnosis?

- What other point in the history u want to know?
- What important signs u want to examine?
- What is most likely underlying diagnosis?
- what are the common complication that he might develop?

<u>Case 2</u>: This 2 years-old child presented with fever for the last 4 days that increase more today with erythematous generalized rash.

Examination showed a miserable child with this rash over all his body, you notice that he also has bilateral red congested eyes, and watery discharge from both ears

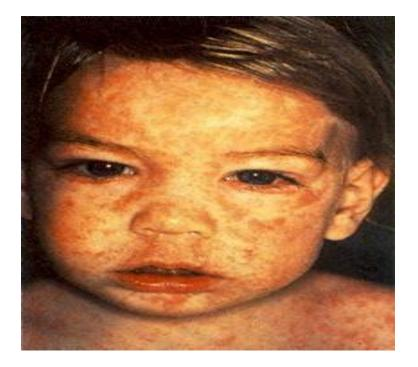

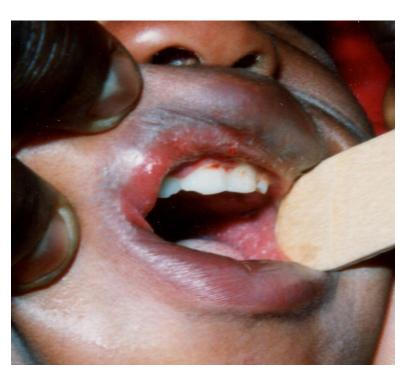

• What other point in the history u want to know?

- What other point in the history u want to know?
- What important signs u want to examine?

- What other point in the history u want to know?
- What important signs u want to examine?
- What is most likely underlying diagnosis?

- What other point in the history u want to know?
- What important signs u want to examine?
- What is most likely underlying diagnosis?
- what are the common complication that he might develop?

Case 3

2 years old boy presented with 2 days history of fever ,frequent bowel motions , refusal to feed and repeated vomiting, O/E: ill- looking child, feverish 38.5 0 C, dehydrated, and with this skin rash.

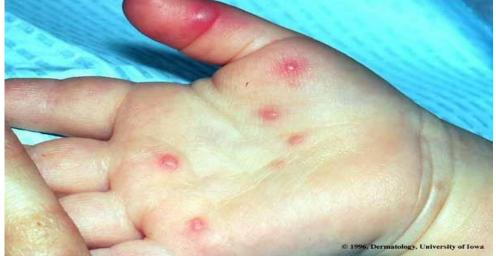

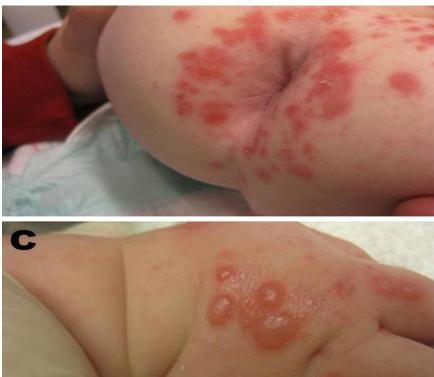

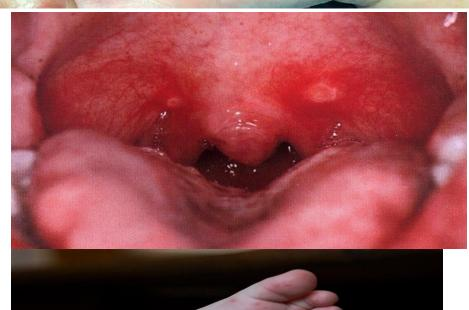

What is your 1st step to manage this child?

What is your 1st step to manage this child? Which lab. Tests you need to do for him?

Case 4

- A 7-year-old female presented with red rashes present on the face appear since last summer that was followed by vesicular lesions and red scaly lesions over the scalp and around the mouth, she have difficulty in eating due to painful oral ulcers.
- Over the last week she developed low-grade fever with pain over right knee and ankle . There was no similar complaint in the family or any episode of gastrointestinal upset for the past 3 months.

there was a significant history of worsening of facial skin lesions after sun-exposure

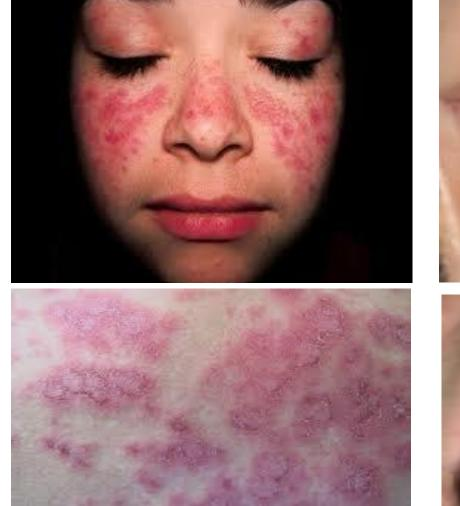

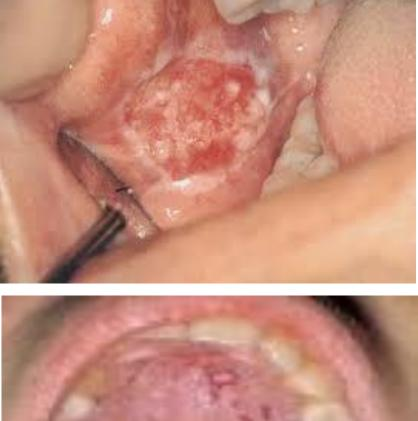

• What other point in the history u want to know?

- What other point in the history u want to know?
- What important signs u want to examine?

- What other point in the history u want to know?
- What important signs u want to examine?
- What lab. Test u need to request?

- What other point in the history u want to know?
- What important signs u want to examine?
- What lab. Test u need to request?
- What is most likely underlying diagnosis?

- What other point in the history u want to know?
- What important signs u want to examine?
- What lab. Test u need to request?
- What is most likely underlying diagnosis?
- what are the common complication that she might develop?

Case 5:2 year old boy developed a high grade fever of 2 days' duration with mild conjunctivitis, erythematous rash and cervical lymphadenopathy. A viral infection was diagnosed and his mother was reassured. When he presented to hospital 3 days later, he was feverish with cracked red lips and red strawberrylike tongue. He was admitted and a full septic screen, including a lumbar puncture, was performed all were negative.

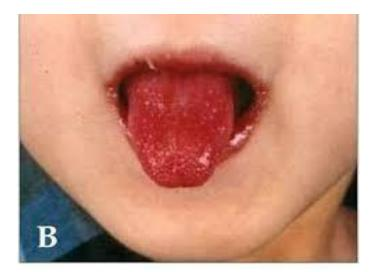

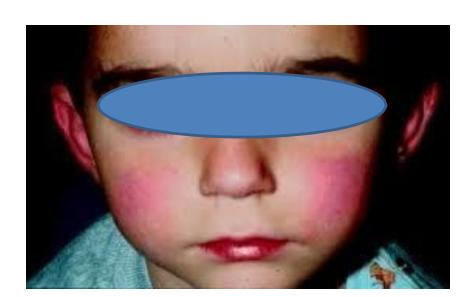

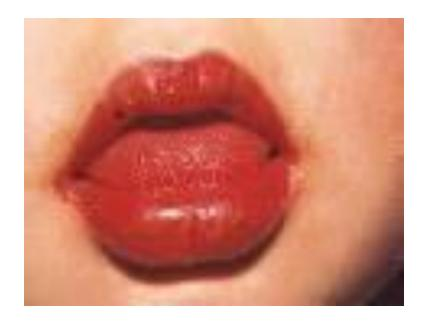

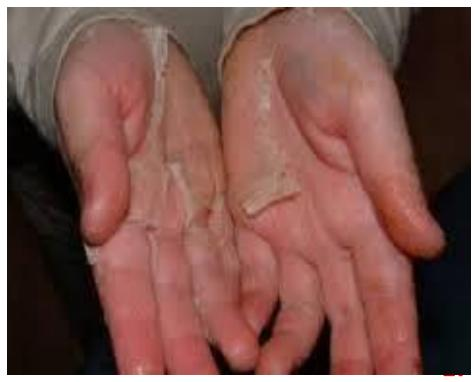

a. What important signs u want to examine?

- a. What important signs u want to examine?
- b. What lab. Tests you should send for him?

- a. What important signs u want to examine?
- **b.** What lab. Tests you should send for him?
- c. What is your provisional diagnosis?

- a. What important signs u want to examine?
- b. What lab. Tests you should send for him?
- c. What is your provisional diagnosis?
- d. What are the complications might affects her?

•Thank you