Kufa Journal for Veterinary Medical Sciences Vol.(5), No.(2) 2014



## Kufa Journal for Veterinary Medical Sciences

www.vet.kufauniv.com



# Histopathological Study Of The Effect Of Low Level Laser And Biatain Ag Non-Adhesive Dressing On The Avulsion Wound Healing In Rabbits

Ammar Maatoq hashim\*, Luay Ahmed Naeem\*, Saleh Kadhim\*\*
Majeed, Abdulbari A Sahi

\*Department of Surgery, Veterinary Medicine College, University of Basra \*\*Department of Pathology, Veterinary Medicine College, University of Basra Email:luayluay79@gmail.com

#### **Abstract**

The aims of this study was to compare between the effect of Low level Laser and Biatain Ag non-adhesive dressing on healing of avulsion wound in rabbits. Eighteen adult healthy rabbits were used. It is divided in to two equal groups, Laser group, and Biatain Ag group, also each group divide into three equal sub group for histopathological study at 1 week, 2 week and 3 week post operation. The avulsion wound was done on the back(dorsal) after general anesthesia by blade 1 cm. post-operation, in laser group, the rabbits were exposed to low level laser for 5 minute/daily to period 1week, 2week, 3week continuously, but in Biatain Ag group, the avulsion wound was dressing by Biatain Ag non-adhesive dressing and it fixed on wound by blaster and continuous to 1week, 2week, 3week.

The histopathological examination appear in first week, both groups showed ulceration but in biotin group showed more ulceration than laser group.

In two week, laser group some animals showed absence of ulceration with dermal fibrosis. In two week, in biatain group showed reduce the size ulcer with dermal fibrosis.

In three week, laser group showed complete healing with moderate thickening of epidermis and hyperkeratosis with dermal fibrosis. While biatain group showed complete healing with marked dermal fibrosis but presence of foci of hair folliculitis. Conclusion In two week, laser group all showed healing of ulcer except one animal while biatain group there was only reduce size of ulcer but not complete healing..

Key words: Laser, Biatain, wound, Radiation

# دراسة نسيجية لتأثير الليزر وضمادة البياتين الغير ملصقة على شفاء الجروح القلعية في الارانب

عمار معتوق هاشم \*, ولؤي أحمد نعيم \* وصالح كاظم مجيد \*\* وعبد الباري عباس ساهي \* \* فرع الجراحة كلية الطب البيطري جامعة البصرة

\*\*فرع الامراض كلية الطب البيطري جامعة البصرة

الخلاصة

الهدف من هذه الدراسة والمقارنة بين تأثير الليزر وضمادة البياتين الغير ملصقه على شفاء الجروح القلعية في الارانب استخدمت ثمانية عشر ارنبا سليم وبالغ وقسمت الى مجموعتين متساويتين (مجموعة الليزر ومجموعة البيانين)عملت الجروح القلاعية على الظهر بواسطة المشرط الجراحي بعد التخدير العام يعد اجراء العملية مجموعة الليزر عرضت الارانب الى الليزر لمدة خمس دقائق يوميا لفترة اسبوع اسبوعين ثلاث اسابيع اما مجموعة البيانين ضمدت الجروح بواسطة ضمادة البيانين وثبتت على الجروح بالصق (بالستر) واستمرت لمدة اسبوع, اسبوعين بثلاث اسابيع. الفحص النسيجي ببين في الاسبوع الاول ان في كلا المجموعتين وجود نقرح لكن في مجموعة البياتين التقرح اكثر شدة. في الاسبوع الثاني يرى عدم وجود التقرح في ارنبين في مجموعة الليزر مع تليف الادمة الما في مجموعة البياتين يرى صغر حجم التقرح مع تليف الادمة. في الاسبوع الثالث وجد في مجموعة الليزر شفاء تام للتقرح مع تثخن معتدل للأدمة وزيادة الكرياتتين وجد في مجموعة البياتين شفاء تام للتقرح مع وجود بؤر التهاب الجريبات الاستنتاجات في الاسبوع الثاني في مجموعة الليزر يكون شفاء تام للتقرح في ارنبين ما عدا ارنب إما مجموعة البياتين لوحظ قلة حجم التقرح لكن لا تشفي تماما

#### **Introduction:**

Wounds are the most common injuries encountered in both humans and animals. Depending on the depth and the possibility of contamination, wounds may produce local or secondary phenomena, local or general, affecting the health status and patient behavior. In the case of simple uncomplicated wounds, healing process is conducted in the form of sequence of morphological changes which is named sanatio per primam intentionem" and usually lasts between 8 and 12 days (1).

Complete healing may occur after 3 weeks This healing period can be shortened by using the low power laser radiation Wound healing and tissue repair are complex process that involve a series of biochemical and cellular reaction (2,3). Immediately an injury the healing following process begins by getting rid of damaged tissue, then rebuilding

healthy connective tissue in a step – by - step manner(4).

The phases of normal wound healing include homeostasis. proliferation inflammation, remodeling. Each phases of wound healing is distinct, although wound healing process is continuous with each phase overlapping next(5). The redness, swelling, heat pain of inflammation natural signs of the healing process (3). Wound healing must occur in a physiologic environment conducive to tissue repair and regeneration (5)

LLLT; (also known as biostimulation and photobiostimulation) is a form of involves phototherapy that the application of low-power monochromatic and coherent light to injuries and lesions in order to stimulate wound healing. LLLT has been shown to increase the speed, quality and tensile strength of tissue repair, resolve inflammation provide relief pain (supporting literature is reviewed later in the article). Lasers are already used in a variety of medical and surgical fields, including dentistry, chiropractice, osteopathy, physiotherapy,cosmetic, pain attenuation, wound healing and acupuncture to name but a few (Walsh, Therapeutic mechanisms of laser, laser promotes healing and reduces pain through several therapeutic mechanisms: Stimulation of collagen production, Alteration of DNA synthesis, Improves the function neurological damaged Increased ATP production by the mitochondria and increased oxygen consumption on the cellular level, which may result in muscle relaxation, Increased serotonin and increased Increased endorphins inflammatory effects through reduced prostaglandin synthesis, **Improved** blood circulation to the skin in cases like neuralgia and diabetes mellitus, Decreases permeability of the membrane of the nerve cells for Na/K causing hyperpolarisation, Increased lymphatic flow and decreased edema (6).Biatain foam was introduced as early as the 1970s. Biatain foam is a soft. pliable dressing which comprised of an outer layer that helps guard against bacteria and infection, and an inner foam layer that assists with absorbing fluids (exudates) during the healing process. Biatain dressing "locks" in the secretions while still allowing for a moist atmosphere, which aids in the healing process(7).

Biatain foam dressing is used in wounds with low-to-high exudates levels. Currently, Biatain foam may be used for a wide variety of wounds such as pressure ulcers, venous legulcers and non-infected diabetic foot ulcers. It may also be used for second-degree burns, wounds due to surgery (post-operative wounds) and even minor abrasions(8).

Wounds normally produce a fluid discharge composed of tissue fluids, proteins, and cellular materials such as white blood cells and other substances. This discharge has a tendency to leak and cause damage to surrounding Furthermore. normal tissues. discharge may provide an environment in which harmful bacteria may grow. Biatain is able to reduce the potential harmful effects of this exudates by effectively absorbing it while still providing a moist wound healing environment. This results in enhanced wound healing and reduced wound leakage(7).

Biatain foam also provides higher patient comfort due to its soft, flexible nature, and offers more convenience since the dressings don't have to be changed as frequently(9,10)

#### . Materials and Methods: Experimental Animals:

In this study were used 18 from adult health rabbits were randomly selected, 5-month old, weighting 1.5-2 kg, were housed in clear wood cages and fed with vegetables and tap water under the same of laboratory environment. These animals divided into two groups: irradiated group include He-Ne laser group and biatain group each group contain 9 rabbits, first group was exposed to first wavelength 632.8 nm

and the second group was contain 9 rabbits.

#### Laser Devices:

• He-Ne (632.8nm) laser unit emitting red light with 1 mw maximum power was radiated with a manual k1 probe in direct and continuous wave (Cw) from (Griffin &George-London) figure (1)..



Fig (1): He-Ne Laser

#### . Method:

#### Animals Preparation and Anesthesia:

All the rabbits were anesthetized with intramuscular administration (I.M.) of 10mg\kg body weight xylazine hydrochloride and 0.5 mg/kg body weight ketamine hydrochloride(22). Make avulsion wound in the back (dorsal) of the rabbit by scalpel after that give the rabbits systemic antibiotic (penicillin and streptomycin) for four days.

#### Experimental Design:

the adult animals divided randomly in to two groups:

1-Biatain group: contain 9 rabbits, and divided in three sub groups, post make the avulsion wound, put the COMFEEL **PURILON**<sup>TM</sup> **GEL** viscosity hydrogel (Sterile) High maintains moist wound environment, while assisting autolytic in debridement fig(4), and then dressing the wound by biatain foam dressing for three period 7 days, 14 days, 21 days fig(5). At the end of all period, the specimens were taken from target tissue and fixed immediately in 10% formalin.

2-Irradiated group: contain 9 rabbits and divided in three subgroups:

♦He-Ne laser group (9 rabbits), animals of this group were fixed on coach and prevent them from the motion during exposure period. The animals were exposed to 632.8 nm wavelength of this laser after put them on distance 10 cm between the light

source of laser and the target tissues of the wound fig(3). Laser rays were given once daily at 5minutes for7, 14 and21days.

At the end of exposure time of each group with the laser group,

specimens were taken from the target include the skin, all the tissue specimens of whole target were fixed immediately in 10% formalin and Bouin's solution for at least 48 hrs for histological examination

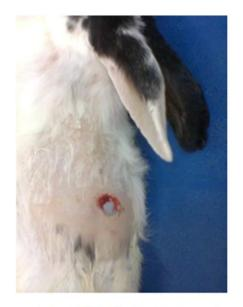

Figure(2):Make Avulsion wound

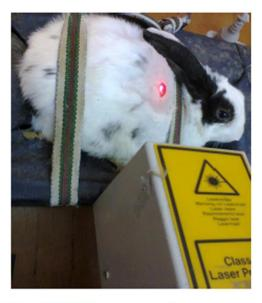

Figure(3):Rabbit exposure to Laser

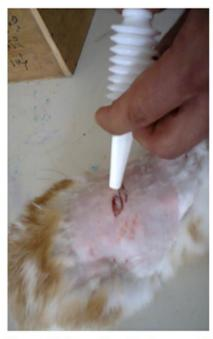

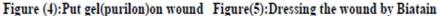



#### Photographic and Microscopic examination:

The histological sections were studied under the light microscope on 10x, 40x and the photographic pictures were taken for the sections of tissues by using microscope with camera (Leica DM 500 from Germany).

#### **Results**

#### **Histopathological Findings:**

### 1-Biotin group:

#### A-One week period:

Very large and sever ulceration and with moderate dermal fibrosis with absence of hair follicles and sebaceous glands, in adjacent area moderate epidermal thickening and hyperkeratosis.

#### **B-Two week period:**

Reduce size of ulceration and dermal fibrosis and reduce hair follicles and sebaceous glands.

C-Three week period : no ulceration but mark dermal fibrosis extending into subcutaneous all so some areas in dermis of mononuclear evidence infiltration of hair as folliculitis of hair follicle.

#### 2-Laser group:

#### A-One week period:

Large area of ulceration in adjacent moderate thickening of epidermis with hyperkeratosis, Permanente dermal fibrosis associated with reduce number hair follicles and sebaceous glands. there were version in the side of ulcer and thickening of epidermis and hyperkeratosis but all showed marked dermal fibrosis with reduce hair follicles and sebaceous glands.

#### B. two week period:

Some of animals were large area prominent ulceration, fibrosis associated with reduce of hair follicles and sebaceous glands, in adjacent moderate thickening 4. folliculitis in the dermis.

hyperkeratosis. And in other animals no ulceration but moderate thickening of epidermis and hyperkeratosis and prominent dermal fibrosis with reduce hair follicles and sebaceous glands.

#### C-Three week period:

- 1. No ulceration and moderate thickening of epidermis and hyperkeratosis, with mark dermal fibrosis associate with reduce hair follicle and sebaceous glands. Also sever dermal fibrosis. The difference between laser group and biotin group as follow:
- 1. in first week, both groups showed ulceration but in biotin group should more ulceration than laser group.
- 2. In two week, laser group some showed absence animals ulceration with dermal fibrosis. In two week, in biotin group should reduce the size ulcer with dermal fibrosis.
- 3. In three week, laser group showed complete healing with moderate thickening of epidermis hyperkeratosis with dermal fibrosis. While biotin group showed complete healing with marked dermal fibrosis presence of foci of hair folliculate. Conclusion In two week, laser group all showed healing of ulcer except one animal while biotin group there was only reduce size of ulcer but not complete healing. In the end of three week, laser group showed complete healing with fibrosis and moderate dermal epidermal thickening but biotin group showed also complete healing but with more dermal fibrosis and presence of foci of hair folliculitis in the dermis.



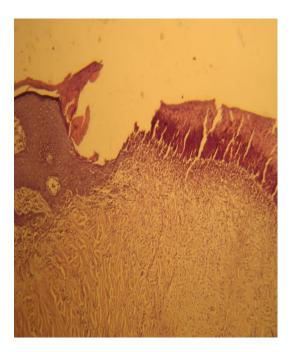



Figure (3): Laser group one week( sever ulceration with scar formation and inflammatory cells)X10.

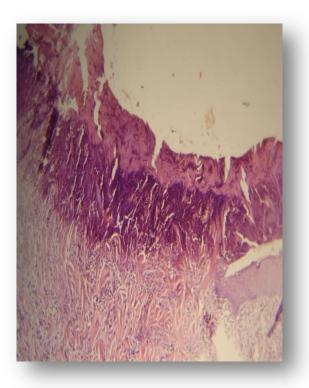

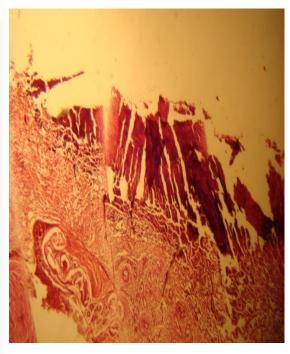

Figure(4): Biatain group one week(sever ulceration with scar formation and inflammatory cells)X40.

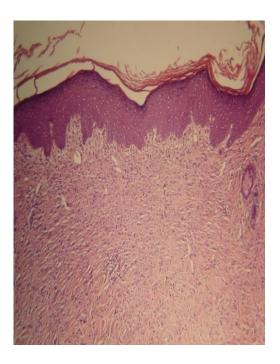

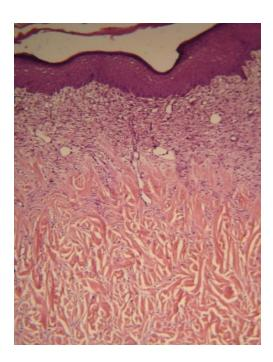

Figure(5): Laser group tow week(Healed ulcer with epidermal thickening and marked dermal fibrosis).X10

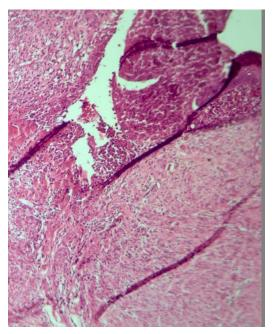

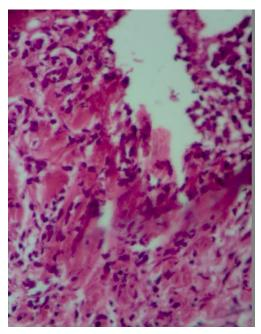

Figure(7): Biatain group tow week(Area of ulceration associated with loss of epidermal linening and heavy infiltration of inflammatory cells)X10, X40.

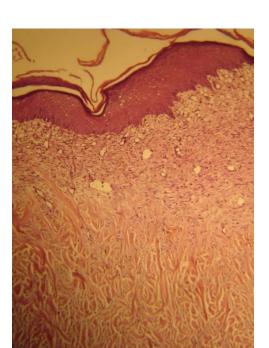

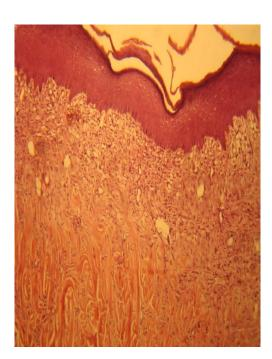

Figure (8): Laser group three weeks (complete healing with marked epidermal thickening and dermal fibrosis, absence of hair follicles and sebaceous glands)X10.

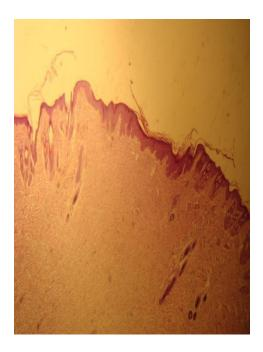



Figure(9): Biatain group three week( Moderate epidermal thickening and marked dermal fibrosis, absence of hair follicles and sebaceous glands) X10.

#### **Discussion:**

Low power laser radiations have been used in medicine for over three decades in many medical centers of the world to treat a wide variety of diseases (acute and chronic musculoskeletal aches and pains, edema, indolent ulcers, chronic inflammation and autoimmune diseases. In all these medical applications, clinical observation, imaging techniques, biochemical and histological examination were used for the evaluation of the effects of laser radiation on the biological tissue(1).

In this paper we have proposed the use of laser and Biatain Ag non adhesive as a useful, rapid and way to evaluate the effect of low power laser radiation and biatain dressing on wound healing based on the changes in the histopathological of the injured area.

Tissue healing is a complex process that involves local and systemic responses. The use of Low Level Laser Therapy (LLLT) for wound healing has been shown to be effective in modulating both local and systemic response. Additionally, LLLT causes the release of healing enzymes, which were required for optimal functioning, as well as the production of

endorphins, which are natural pain killers[Adel et al,2011].

Acceleration wound healing is an important goal in general surgical practice, more importantly wound healing with minimal scar formation is highly advocated in plastic surgery.

In all groups of laser and Biatain group, there were ulceration formation in land 2week of treatment, then absent in 3week, and this result agreed with (Vogensen et al,2008),in that which after one week of treatment the wound(ulcer) was reduce by 30%, and after two week, the ulcer area was reduce by 69%. The reduction continued to a relation reduction of 96% after three weeks. The Biatain Ag nonadhesive demonstrated fast improvement of the wound bed composition and complete healing was obtained within the four &a half weeks treatment period odour was reduce and exudates level decrease continuously (7).

Dermal fibrosis and epidermal thickening can result from increase in inflammatory cells infiltration or epidermal odema associated with enhanced blood flow. In general, fibroblasts are known to be essential in the healing of tissue injuries including surgical wounds, the epithelialization and granulation tissue formation was created in the repair stage; fibroblasts begin to synthesize collagen and ground substances(11,12). The laser-treated group in comparison with the Biatain Ag group showed higher numbers of fibroblast proliferation in the early stage. These observations confirm the results achieved by a previous study(13) that indicated a possibility of laser-induced fibroblast proliferation during healing mechanism. The effect of laser stimulation of fibroblasts on wound regeneration is by maintenance of a high mitotic activity of the fibroblast in the later healing in which it period(14), demonstrated that LLLT preferentially stimulates resting cells rather than proliferating ones. The macroscopic and microscopic results in group II could be due to the increased collagen production by fibroblasts. This in turn affects LLLT in enhancing the job of mononuclear cells through production of leukotrien-B4, which is derived from arachnoid acid and production of interleukin-8. which promote

These results fibroblasts(15). are similar to those in this study. The results showed clear promotion of healing in the treated group in comparison with the control group. LLLT can facilitate wound healing, which may be due to acute inflammation is resolved more rapidly and the proliferation phase of healing begins earlier(16) therefore, the LLLT decreased the inflammatory reaction of wound healing. During the healing stage, some studies revealed the presence of neutrophils at the site of injury at 48-96 hours and reached a peak in 72 hours(17,18).

Biatain Ag releases silver ions according to the amount of exudates present in the wound. The more exudates the more silver is released. The release persists for up to 7 days (19,20). The silver is evenly distributed in the foam. When the dressing is applied, silver is released continuously, depending on the amount of exudates from the wound. Biatain Ag demonstrates wide spectrum antimicrobial efficacy against bacteria that are commonly present in nonhealing wounds3, 8(20,21).

#### References

- 1. Calin, M.A.; Parasca, S.V.; Calin, M.R.; Savatru, D.; & Manea. D. Non invasive. Assessment of low power laser Radiation effect on skin wound healing using infrared thermography. World academy of science, Engineering & Technology (2011) 59.
- 2. Ressel, O.J.: Disk regeneration:
  reveribity is possible in
  spinal osteoarthritis. ICA
  International review of
  chiropractic
  march/April:(1989) 3961.
- 3. Bucci, L.R.: Nutrition to injury rehabilitation and sports medicine. Boca Ronald: CRC press (1995).
- 4. Zainab, B.A. :Clinical and histopathological study of the effect of magnetic field on the healing of open wounds in rabbits Thesis (2009).
- Donglas, M. and Alan,
   L.:Nutritional support for wound healing.

- Alternative medicine review,(2003) 8(4):359-377.
- 6. Arnon, D.; Cohn, M.D. :Evaluation of clinical Data and literature review low level laser therapy for B-cure laser LLL T808 of good Energies.(2009) Pp 2-22.
- 7. Vogensen, H.& Jorgensen, B: Four & ahalf weeks treatment of acritically colonized exuding venous leg ulcer with Biatain Ag Non-Adhesive foam dressing.

  Denmark (2008).
- 8. Kate,P:Wound dressing (Guide lines).Royal united Hospital Bath NHS.(2009),Trust.Versio n 2, Pp:1-25.
- 9. Andersen et. Al., A randomized, controlled study to compare the effectiveness of two foam dressings in the management of lower leg ulcers, OstomyWoundManagem ent, August 2002, vol 48, Issue 8

- 10. Bale, S et al., Time to healing and HRQoL parameters in the treatment of pressure ulcers with foam dressings, presented at the 12th conference of the European Wound Management Association, May 2002.
- 11. Markolf HN. Laser tissue interaction. Fundamental and application. Berlin: Spinger Verlag; 2003. pp. 9–25. (45-147).
- 12. Chukuka SE. Laser photostimulation: An old mystery metamorphosing into a new millennium marvel. Laser Therapy, World Association of Laser Therapy. 2004
- 13. Baxter GD, Hopkins JT, Tood AM,

  Jeff GS. Low level laser
  therapy facilitates
  superficial wound healing
  in humans: A triple-blind,
  sham-controlled study. J

  Athletic
  Training.2004;39(3):223–
  229. [PMC free article]
  [PubMed]

- 14. John LS, Michael MD. Hair regrowth and increased hair tensile strength using the hair Max Laser Comb for Low Level Laser Therapy. (117-120).Inter J Cosmet Surg Aesthetic Derm. 2003;5(2):1133.
- 15. Petrova , M.B. The morphofunctional characteristics of the healing of skin wound in rats by exposure to low-intensity laser radiation.

  Morfologiia. 1992, 102(6): 112-121.
- 16. Mary D. Laser tissue repair, improving quality of life.Department of anatomy and cell biology UMDS Medical and Dental Schools, London. Nursing in practice. 2003;13:1.
- 17. Karu TI, Natalya IA, Sergey FK,
  Ljudmila V, Welser L.
  Changes in absorbance of
  monolayer of living cells
  induced by laser radiation
  at 633, 670 and 820nm.
  IEEE journal on Selected
  Topics in Quantum

Electronics. 2001;7(6):982–988.

- 18. Pugliese LS, Medrado AP, Reis SR, Andrade ZA. The influence of low level laser therapy on biomodulation of collagen and elastic fibers. Pesqui Odontol. 2003;17(4):307–313.[PubMed]
- 19. Dolmer et al. In vitro silver release profiles for various antimicrobial dressings WUWHS, 2004.

- 20. Lansdown et al. Contreet Foam and ContreetHydrocolloid: an insight into two
- 21. Ip et al. Antimicrobial activities of silver dressings: an in vitro comparison. silver-containing new dressings. Journal of Wound Care 2003;12(6):205-210. Journal of Medical Microbiololy 2006;55:59-63.
- 22. Hall, L.W. and Clark, K.W.(1991). Veterinary anesthesia 9th. Ed., Great Britain by press. Avon.Ltd, Filey, North, Your-Shir. PP. :339-350